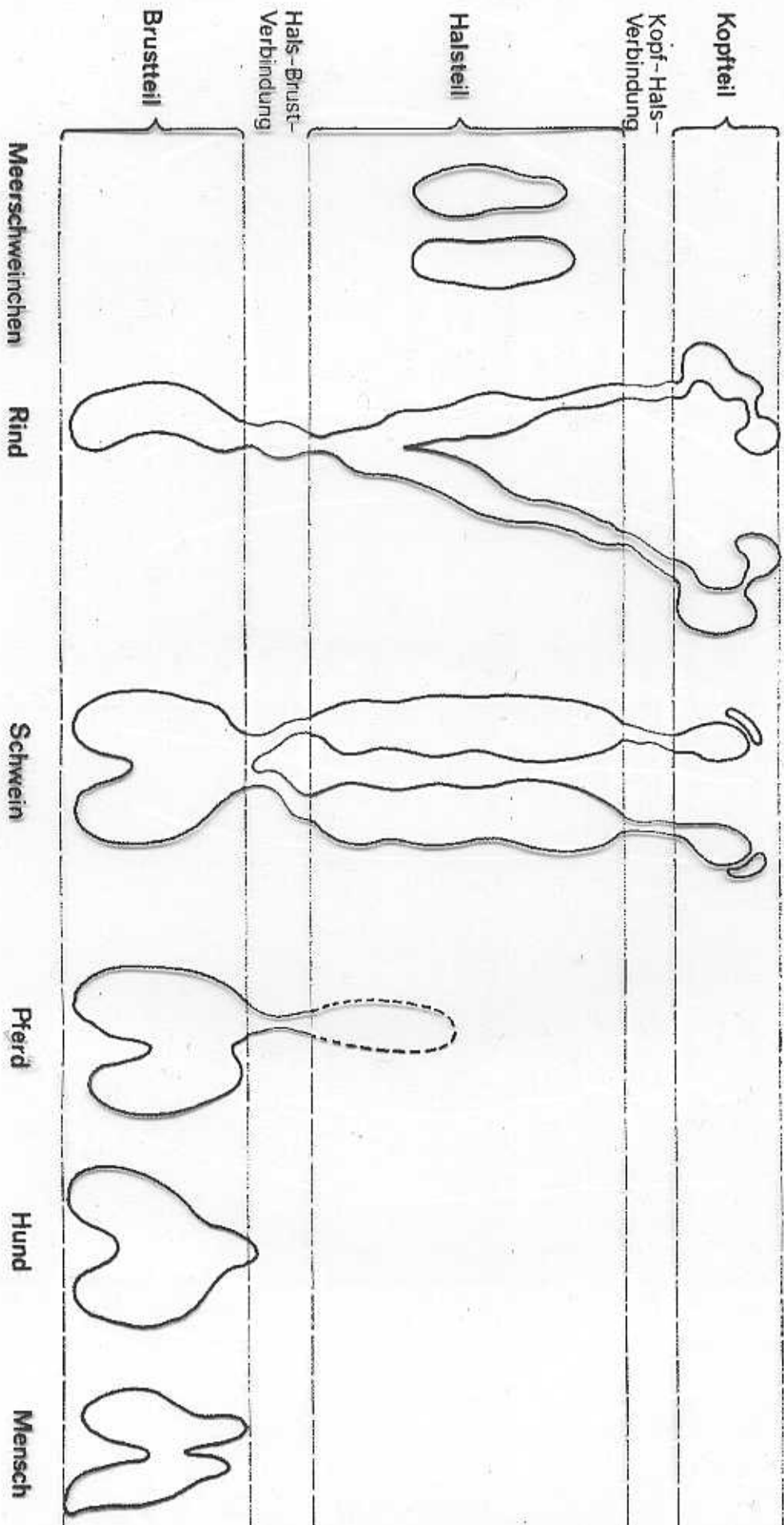




Walden'scher Rachenring

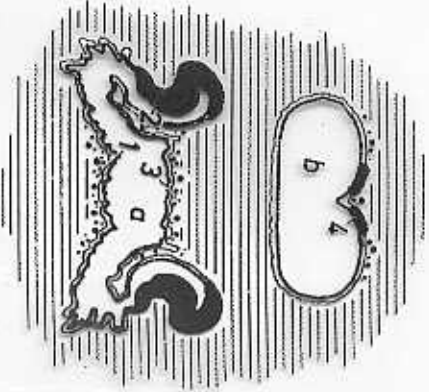

Abb. 73 (Hund)

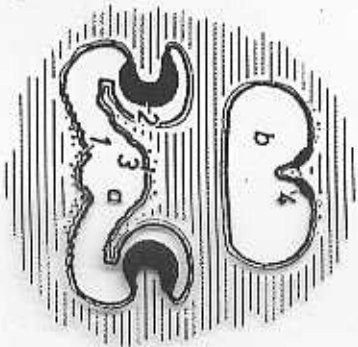

Abb. 74 (Katze)

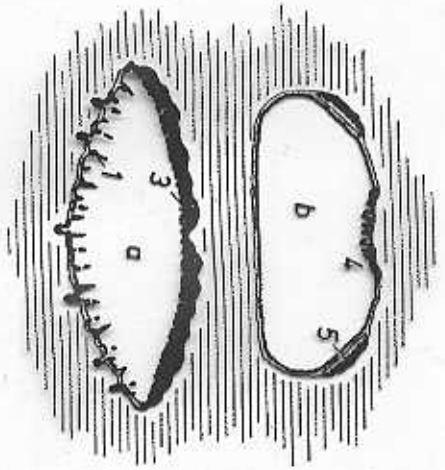

Abb. 75 (Schwein)

- 1) Zungenmandel
- 2) Gaumenmandel
- 3) Gaumensegel-
- mandel
- 4) Rachenmandel
- 5) Tonsillen

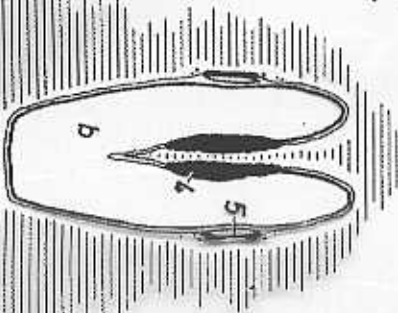

Abb. 76 (Hund)

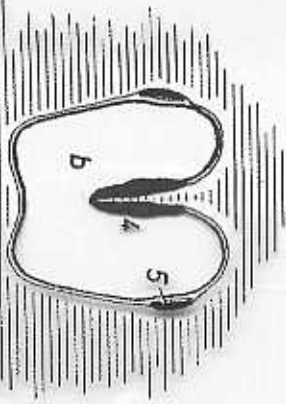

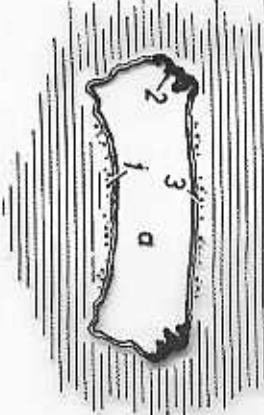

Abb. 77 (Katze)

Abb. 78 (Pferd)

- a) Isthmus faucium
- b) Pars nasalis pharyngis

- 1) Milzarterie
- 2) Trachealarterie
- 3) Pulpaarterie
- 4) Follikelarterie
- 5) Pfortnerarterie
- 6) Milzsinuskapillaren
- 7) } Endothelkapillaren
- 8) }
- 9) Milzsinus
- 10) Pulpaarterie
- 11) Trachealvene
- 12) Milzvene

